Prevertebral Region and Vertebral Triangle



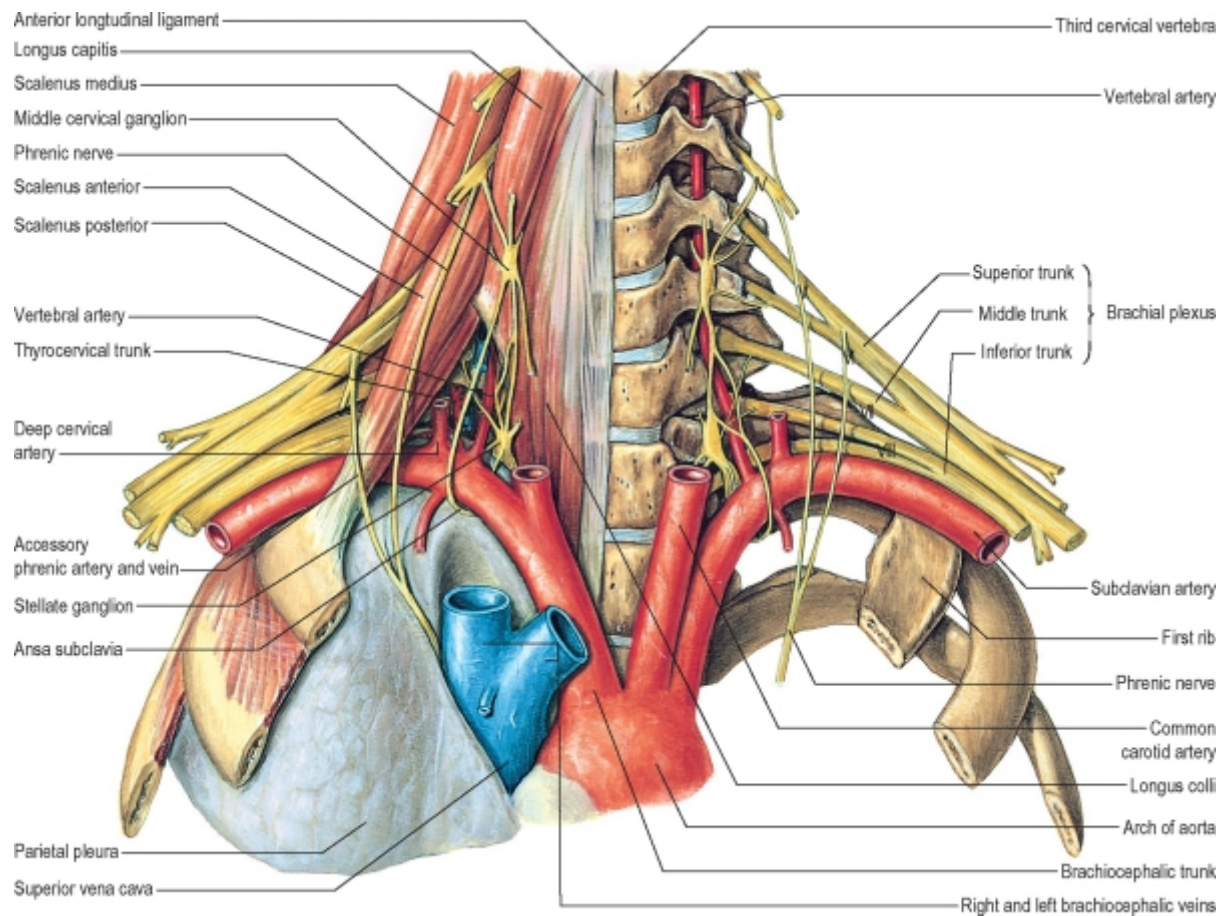

Vertebral Artery and Vein



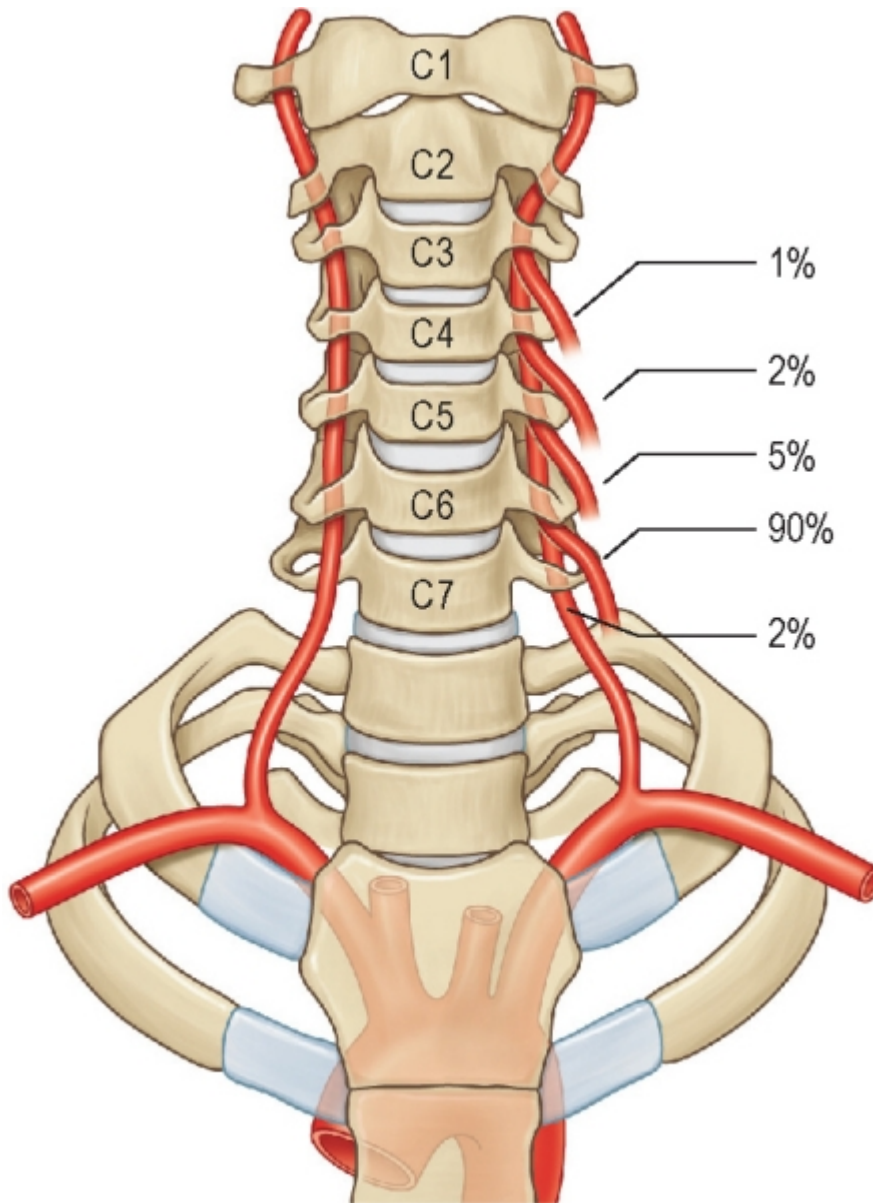

Lateral Superior Prevertebral Region



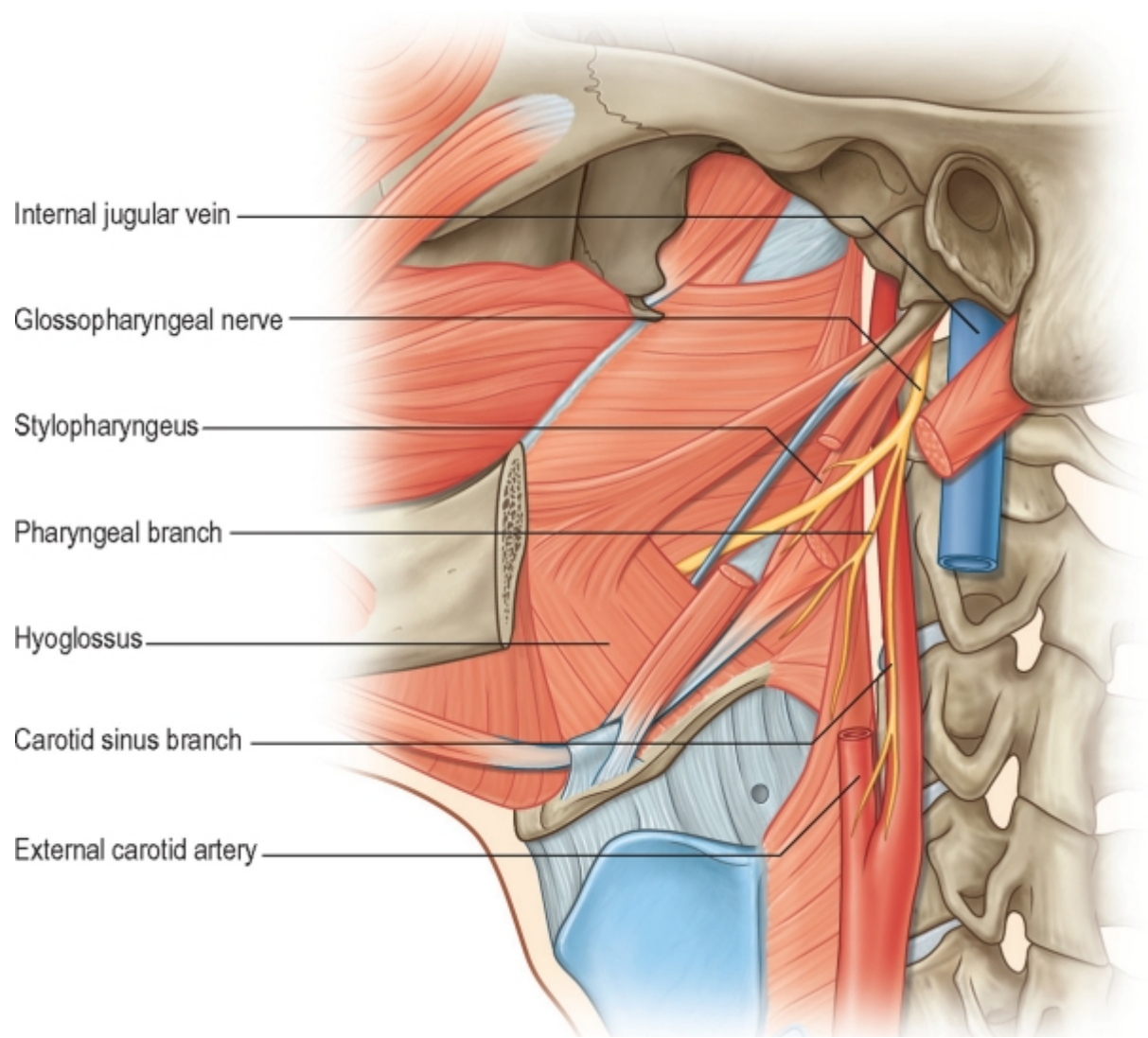

Cranial Nerves V, VII, and IX

